

Delay Task of Gordon Diagnostic System for MJG #001

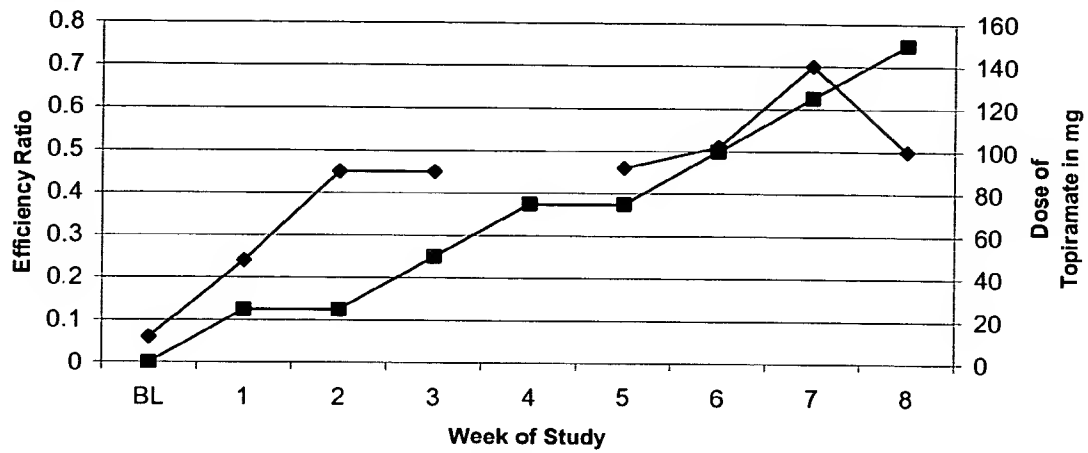

FIG. 1



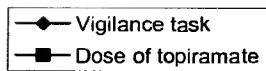

Vigilance Task of Gordon Diagnostic for MJG #001

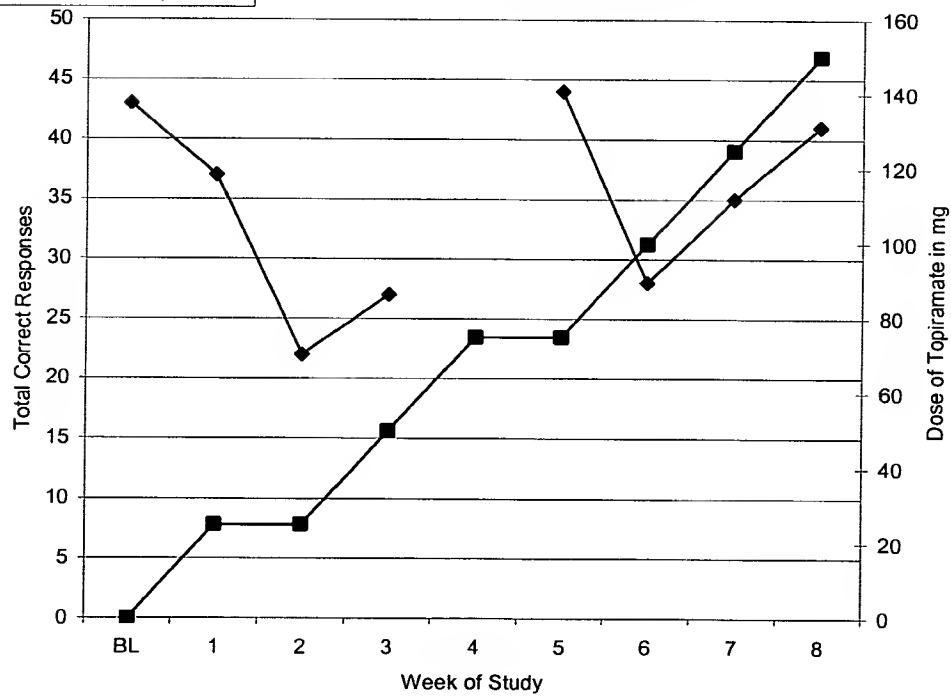

FIG. 2



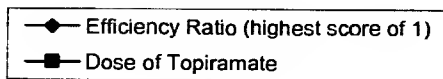

**Delay Task of Gordon Diagnostic System
for JAS #002**

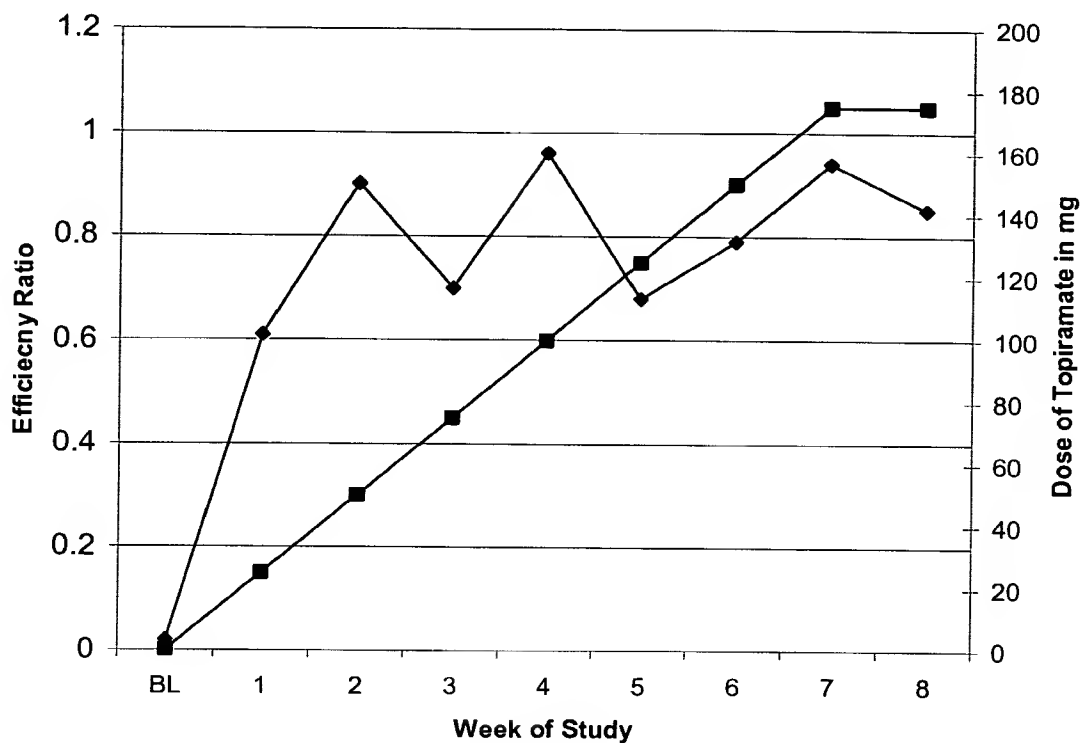

FIG. 3



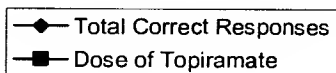

**Vigilance Task of the Gordon Diagnostic System
for JAS #002**

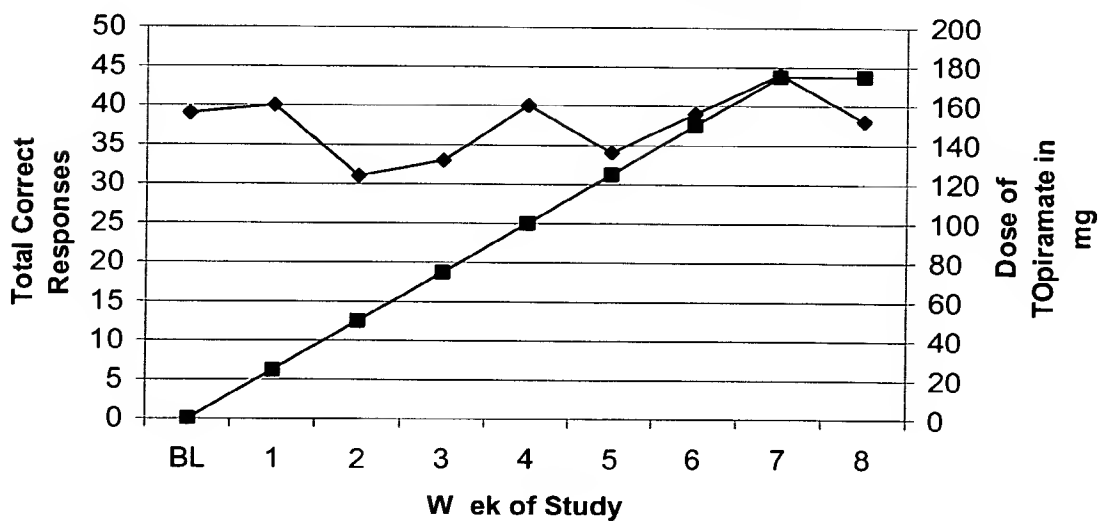

FIG. 4



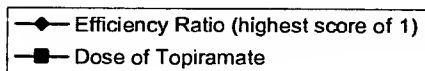

**Delay Task of the Gordon Diagnostic System
for GFV #003**

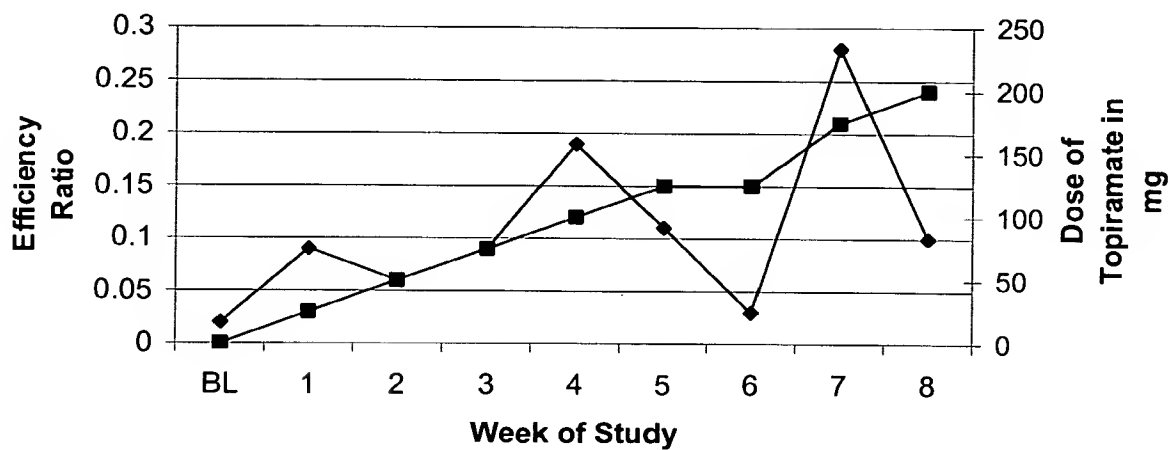

FIG. 5



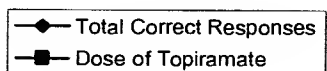

**Vigilance Test of the Gordon Diagnostic System
for GFV #003**

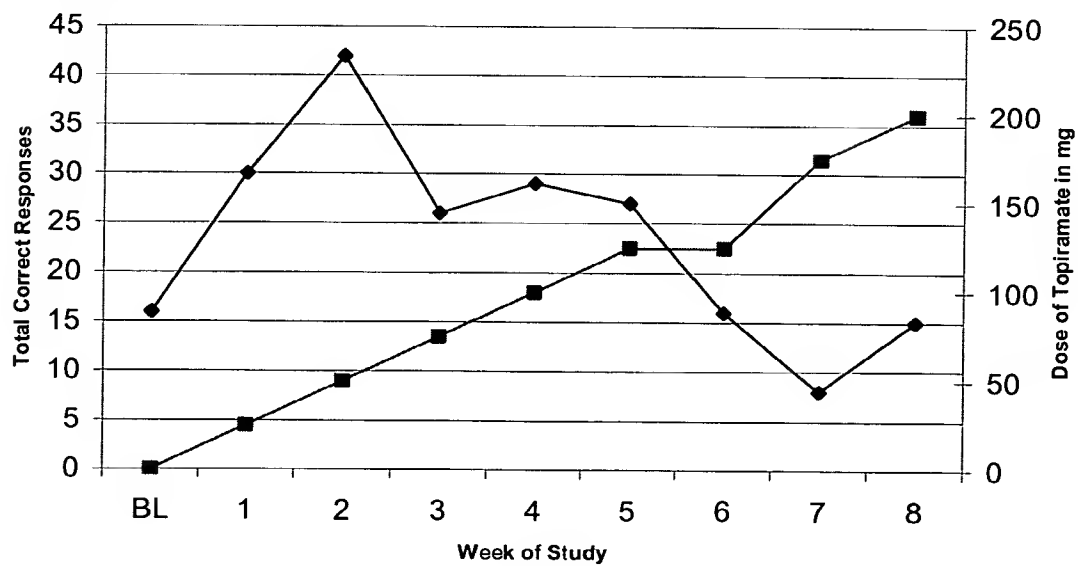

FIG. 6

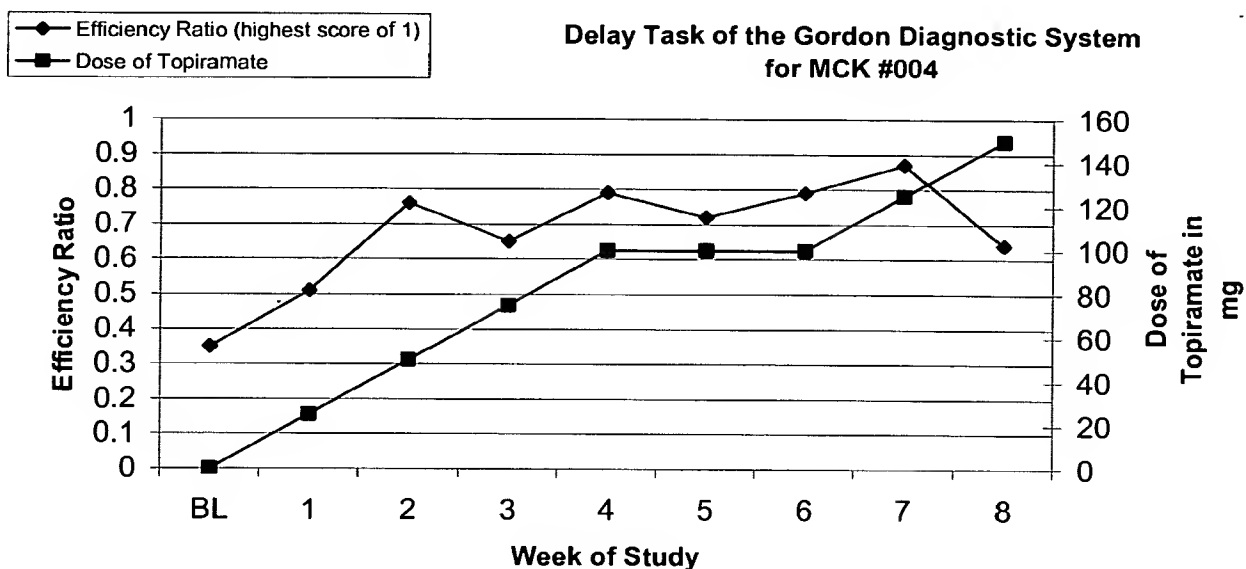

FIG. 7

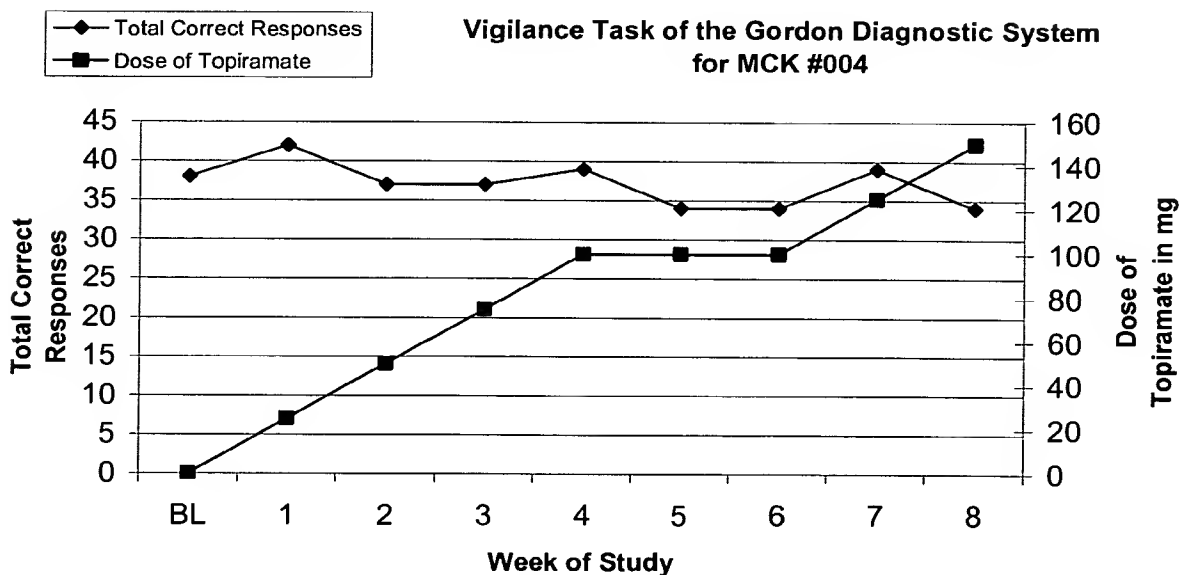

FIG. 8



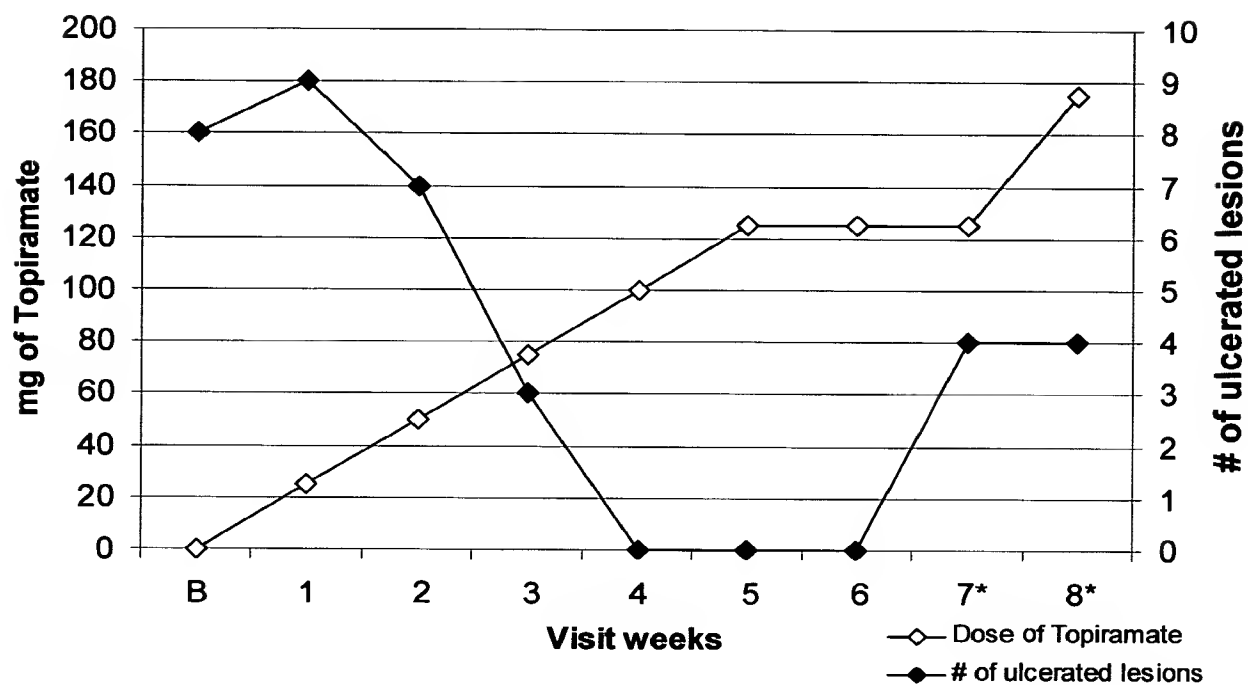

* lesions smaller than previous ones and appeared to result after insect bites

FIG. 14

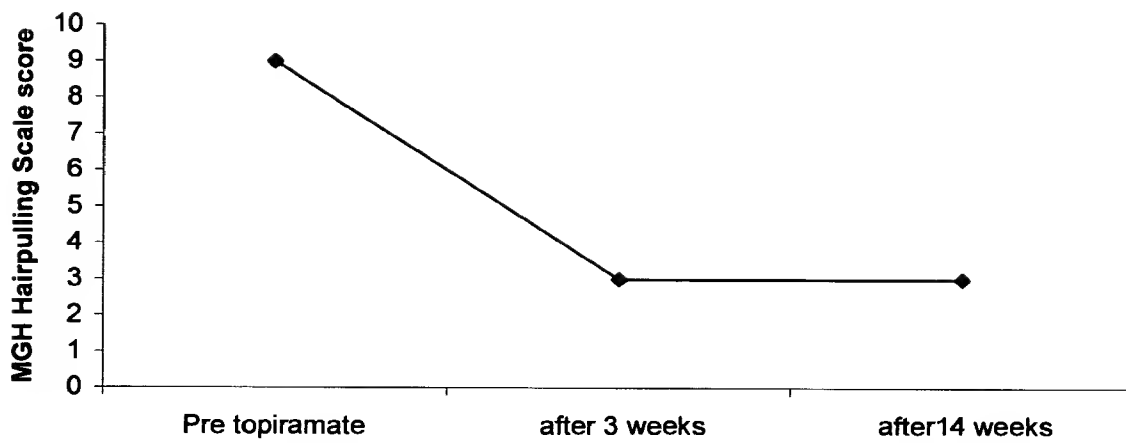

FIG. 16

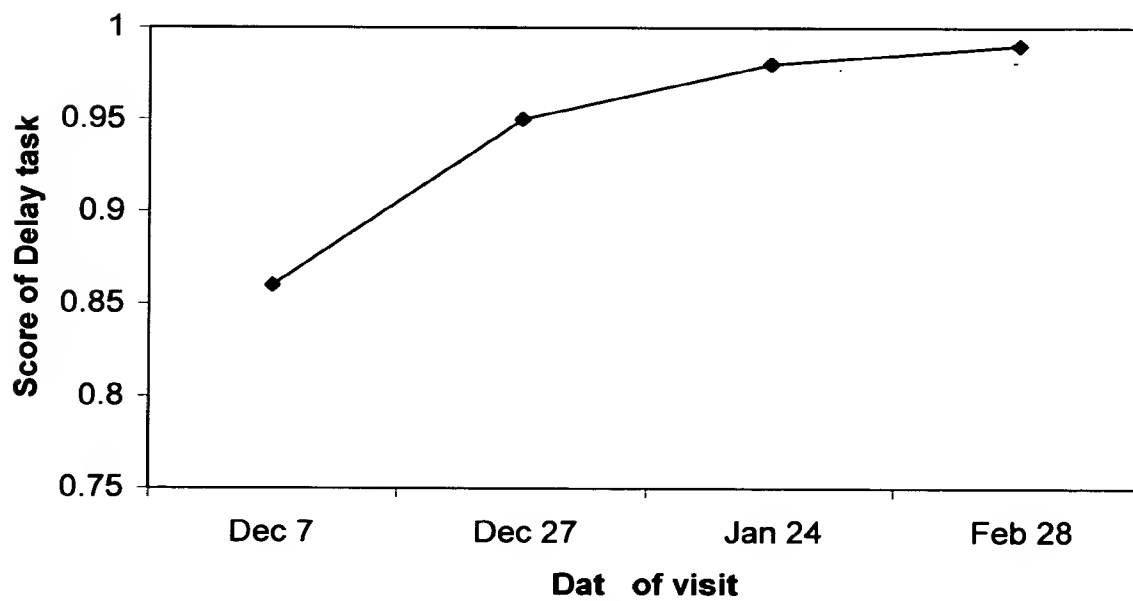

FIG. 17

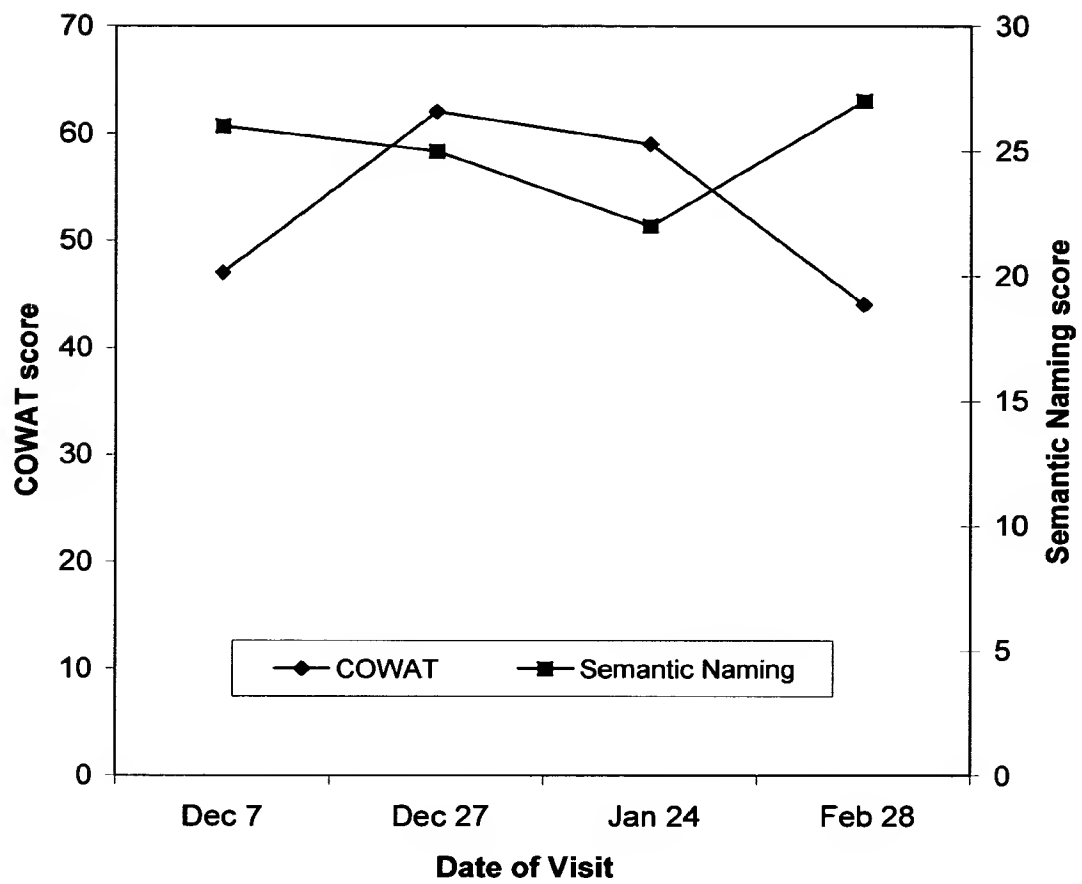

FIG. 18



FIG. 13A



FIG. 13B

FIG. 12A

FIG. 12B

FIG. 11A

FIG. 11B



FIG. 10A

MJG-001

October 27, 2000

75 mg

Patient's right arm skin lesion which had been completely open and wet approximately 1 ½ months earlier shows healing with her decreased skin picking on topiramate



FIG. 10B

MJG-001

November 15, 2000

125 mg

Patient's skin is continuing to heal with decreased skin picking on topiramate.



FIG. 10C

MJG-001

November 20, 2000

125 mg

Patient's skin is showing significant healing with decreased skin picking on topiramate for approximately 2 months.

FIG. 9A

GFV-003
October 30, 2000
25 mg

Patient already showing healing on left arm lesion from decreased skin picking on low dose topiramate for 1 week. This lesion had been wet and oozing 1 week prior.

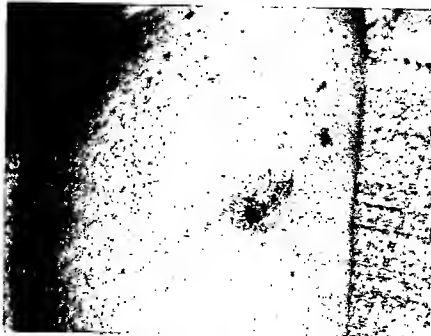

FIG. 9B

GFV-003
November 6, 2000
50 mg

Patient continues showing healing on left arm lesion from decreased skin picking.



FIG. 9C

GFV-003
November 15, 2000
75 mg

Patient continuing to show healing on left arm lesion from decreased skin picking on topiramate as this close up to the lesion shows.



FIG. 9D

GFV-003
November 21, 2000
100 mg

Patient with completely healed over lesion on left arm from decreased skin picking on topiramate.



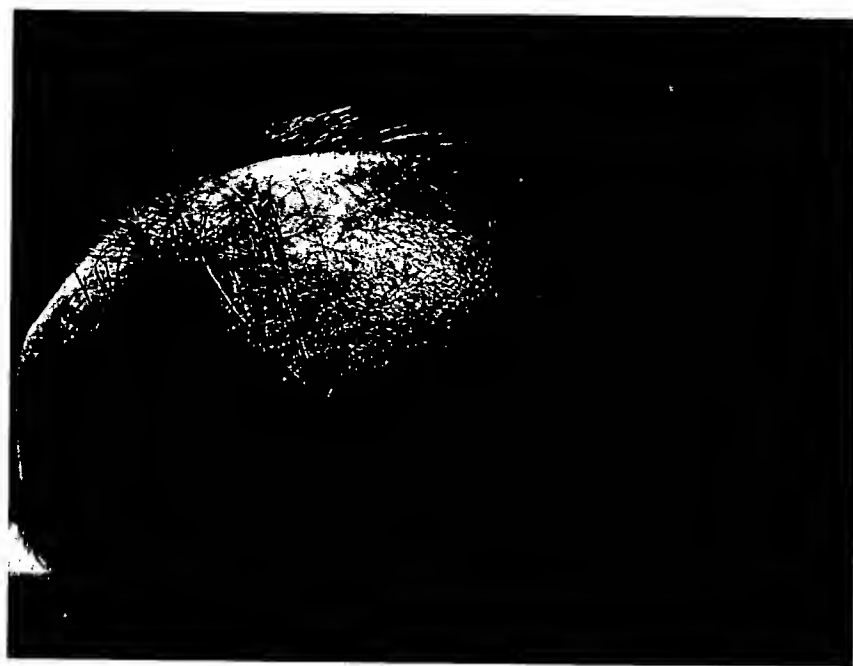

FIG. 15A



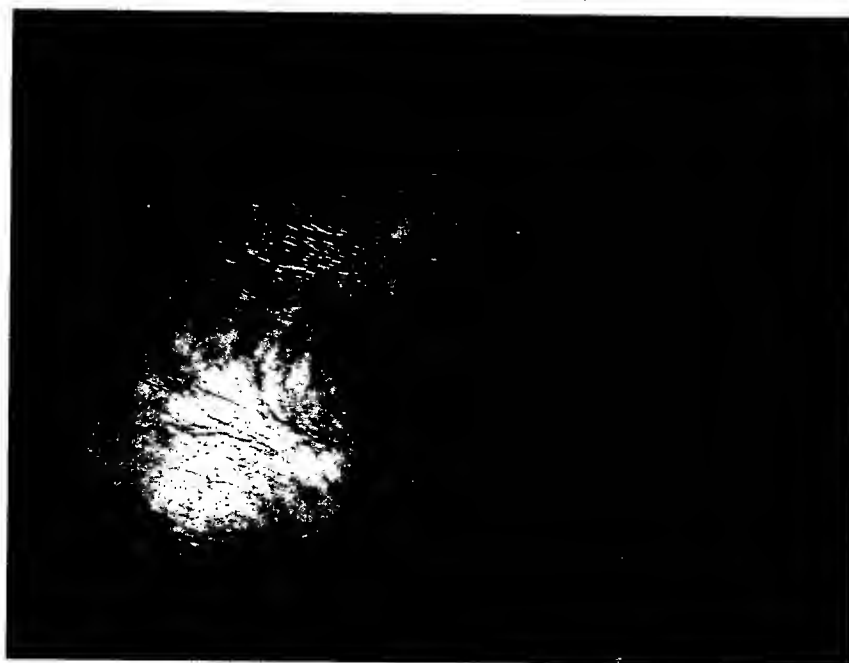

FIG. 15B